Normal Heart



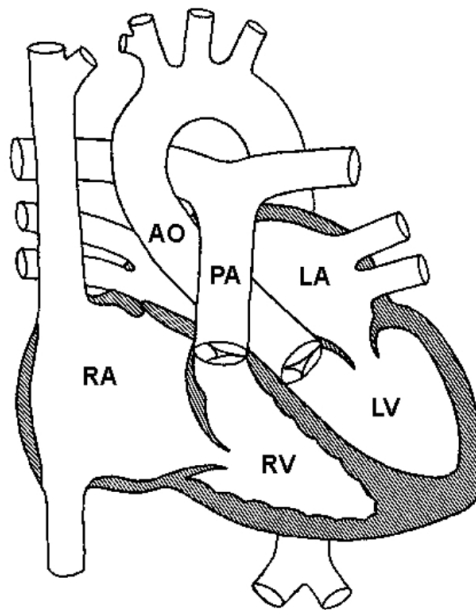

Features:

- Completely normal diagram (all septa intact)
 - Situs solitus
 - Levocardia
- Normal atrioventricular connections
- Normally connected great arteries

D. Mayer and C. Mullins, *Congenital Heart Disease, A Diagrammatic Atlas*. New York: Alan R. Liss, Inc, 1988. p. 5.

This material is used by permission of Wiley-Liss, a subsidiary of John Wiley & Sons, Inc.